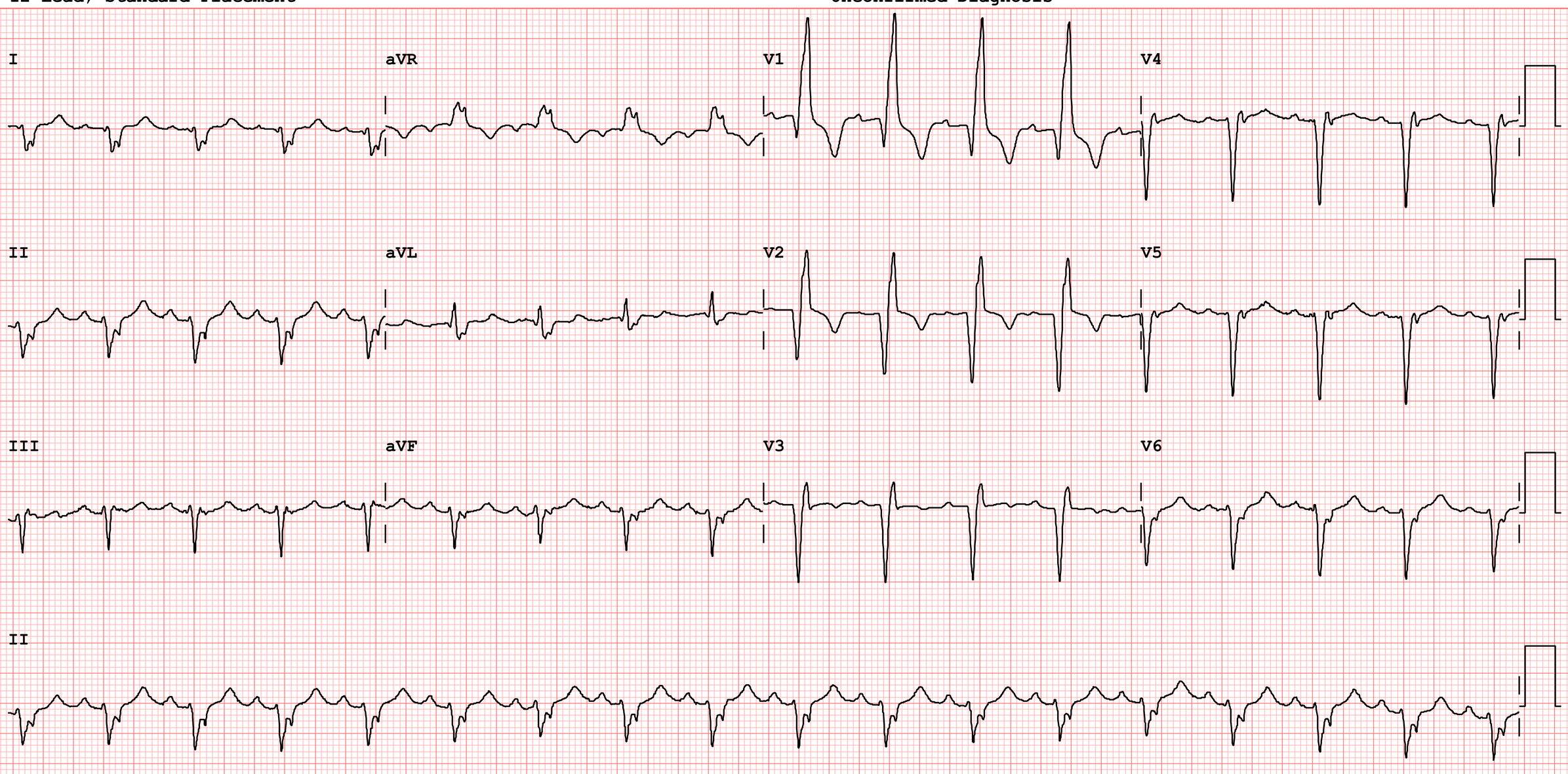
YERAMALA SAMBASHIVAREDDY 29/08/2020 18:21:49

55 Years Male SRINIVASA HEART CENTRE,HNK,WGL.

Rate	105	. SINUS TACHYCARDIA.....rate> 99
RR	571	. RIGHT BUNDLE BRANCH BLOCK.....QRSd>120, terminal axis(90,270)
PR	166	. ANTEROSEPTAL INFARCT, AGE INDETERMINATE.....Q >35mS, T neg, V1-V2
QRSD	147	. LATERAL LEADS ARE ALSO INVOLVED.....lat Q or ST-T abnormalities
QT	327	
QTcB	433	
QTcF	394	
--AXIS--		
P	75	
QRS	-117	
T	52	

- ABNORMAL ECG -

12 Lead; Standard Placement Unconfirmed Diagnosis



Device: Speed: 25 mm/sec Limb: 10 mm/mV Chest: 10.0 mm/mV F 60~ 0.15-150 Hz 100B CL P?